



Figure 1. The enhanced image acuity of digital radiographs facilitates more accurate diagnosis and identification of furcation defects.



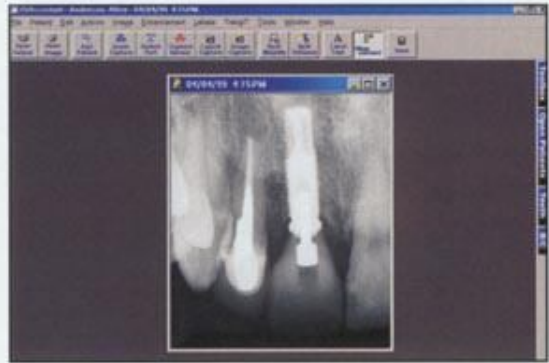

Figure 2. Following implant and restoration placement, digital radiographs may be magnified to confirm complete healing and integration of the prosthesis.



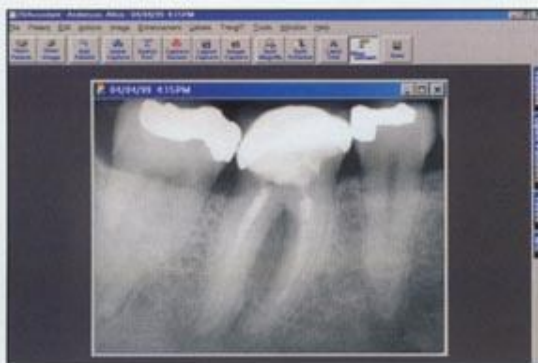

Figure 3. Image enhancement features contained in the intuitive interface enable clinicians to immediately verify a patient's preoperative root canal condition.



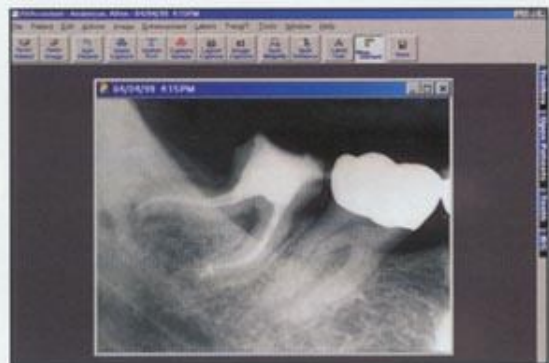

Figure 4. The comfortable size of the digital radiography sensor facilitates immediate postoperative confirmation of endodontic therapies.